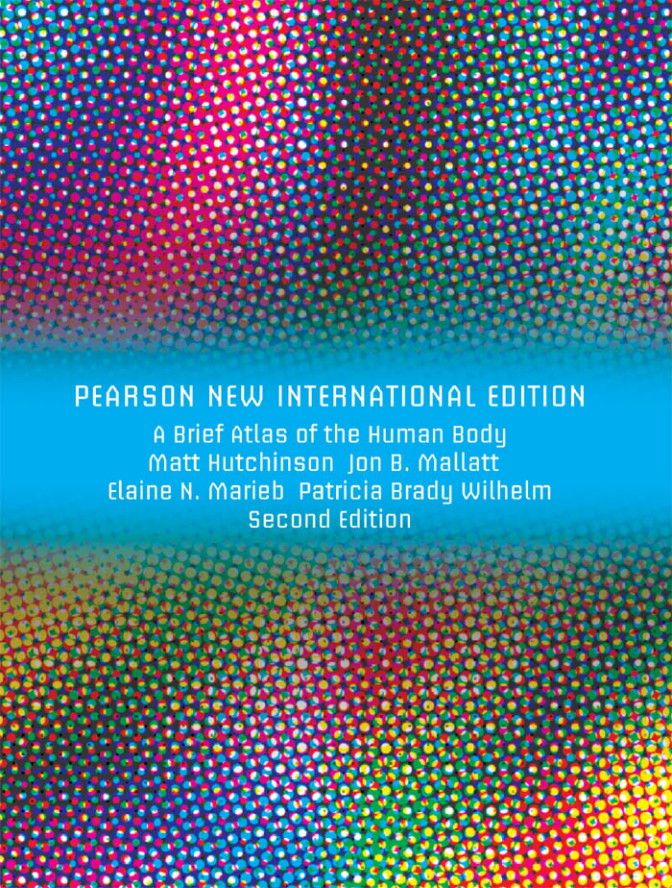




PEARSON NEW INTERNATIONAL EDITION

A Brief Atlas of the Human Body

Matt Hutchinson Jon B. Mallatt

Elaine N. Marieb Patricia Brady Wilhelm

Second Edition

Pearson New International Edition

A Brief Atlas of the Human Body
Matt Hutchinson Jon B. Mallatt
Elaine N. Marieb Patricia Brady Wilhelm
Second Edition

PEARSON

Brief Atlas of the Human Body, A

Table of Contents

Cover

Table of Contents

1. Epithelial Tissues
2. Connective Tissues--Connective Tissue Proper
3. Connective Tissues--Cartilage
4. Connective Tissues--Bone
5. Connective Tissues--Blood
6. Muscle Tissue--Skeletal Muscle
7. Muscle Tissue--Cardiac Muscle
8. Muscle Tissue--Smooth Muscle
9. Nervous Tissue
10. Select Organs
11. Skull, Anterior View
12. Skull, Right External View of Lateral Surface
13. Skull, Internal View of Left Lateral Aspect
14. Skull, External View of Base
15. Skull, Internal View of Base
16. Frontal Bone
17. Occipital Bone
18. Temporal Bone
19. Sphenoid Bone
20. Ethmoid Bone
21. Mandible
22. Maxilla
23. Palatine Bone
24. Bony Orbit

Table of Contents

- 25. Nasal Cavity, Left Lateral Wall
- 26. Fetal Skull
- 27. Articulated Vertebral Column
- 28. Various Views of Vertebrae C1 and C2
- 29. Cervical Vertebrae
- 30. Thoracic Vertebrae
- 31. Lumbar Vertebrae
- 32. Sacrum and Coccyx
- 33. Thoracic Cage
- 34. Scapula and Clavicle
- 35. Right Humerus
- 36. Right Ulna and Radius
- 37. Bones of the Right Hand
- 38. Bones of the Male Pelvis
- 39. Right Femur
- 40. Right Tibia and Fibula
- 41. Bones of the Right Ankle and Foot
- 42. Abdominal Muscles
- 43. Superficial Muscles of the Thorax
- 44. Right Shoulder and Triceps of the Left Arm
- 45. Right Forearm and Wrist
- 46. Wrist and Hand
- 47. Superficial Muscles of the Superior Gluteal Region
- 48. Superficial Muscles of the Left Lower and Right Upper Thigh
- 49. Leg
- 50. Foot
- 51. Right Lower Face and Upper Neck
- 52. Muscles, Blood Vessels, and Nerves of Neck
- 53. Sagittal Section of the Head

Table of Contents

- 54. Left Nasal Cavity, Lateral Wall
- 55. Right Cerebral Hemisphere
- 56. Ventral View of the Brain
- 57. Midsagittal Section of the Brain
- 58. Transverse Section of the Brain
- 59. Brainstem and Cervical Region of the Spinal Cord
- 60. Vertebral Column and Spinal Cord
- 61. Cervical Region of Spinal Cord
- 62. Spinal Cord and Cauda Equina
- 63. Heart and Associated Structures in Thorax
- 64. Heart and Pericardium
- 65. Coronal Section of the Ventricles
- 66. Heart, Posterior View
- 67. Pulmonary, Aortic, and Mitral Valves of the Heart
- 68. Fibrous Framework of the Heart
- 69. Tongue and Laryngeal Inlet
- 70. Diaphragm
- 71. Upper Abdomen
- 72. Liver
- 73. Lower Abdominal Organs
- 74. Small Intestine and Colon
- 75. Vessels of the Gastrointestinal Organs
- 76. Internal Surfaces of the Stomach and Small Intestine
- 77. Retroperitoneal Abdominal Structures
- 78. Kidney, Internal Structure in Frontal Section
- 79. Male Pelvis
- 80. Sections through Male Reproductive Structures
- 81. Female Pelvis
- Index

Table of Contents